# The Head and Face

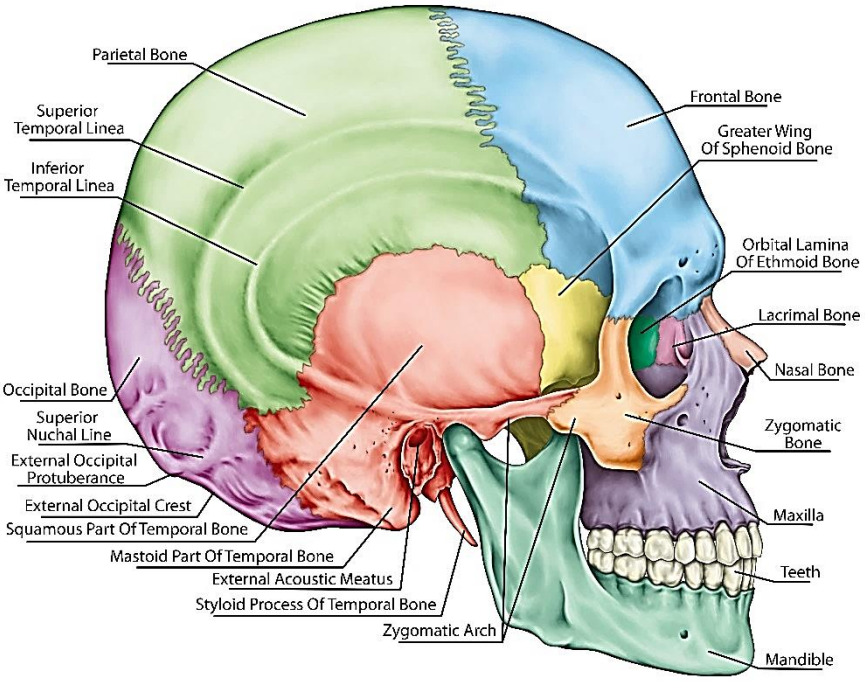


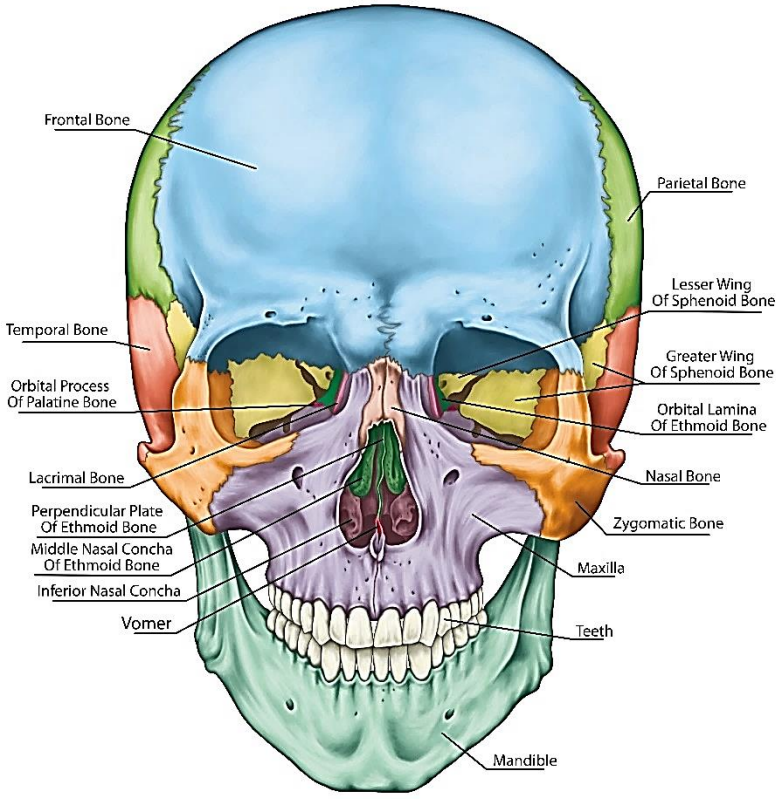


## The Head and Face

Bones:

- Occiput (1)
- Parietal (2)
- Frontal (1)
- Nasal (2)
- Temporal (2)
- Sphenoid (1)
- Zygomatic (2)
- Maxilla (2)
- Vomer (1)
- Ethmoid (1)
- Lacrimal (2)
- Palatine (2)
- Mandible (1)

## Bony landmarks

Superior nuchal line of the occiput

Inferior nuchal line of the occiput

Occipital protuberance

Mastoid process of the temporal bone

Styloid process of the temporal bone

Zygomatic arch of the zygomatic and temporal bones

Condyle of the mandible

Condylar fossa of the temporal bone